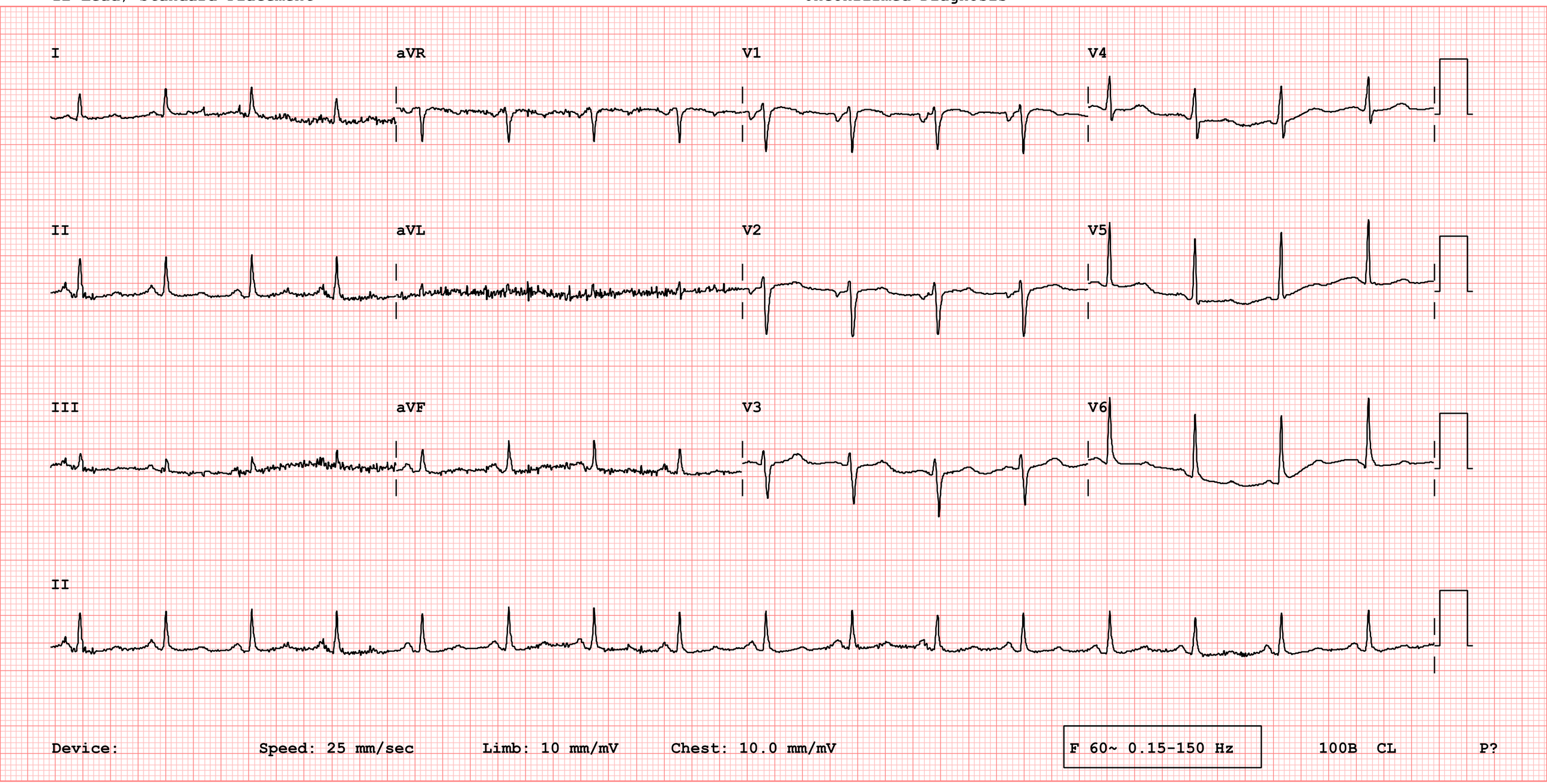
APPALA SAROJANA 15/10/2020 11:25:44

65 Years Female SRINIVASA HEART CENTRE,HNK,WGL.

Rate	96	. SINUS RHYTHM	normal P axis, V-rate 50- 99
RR	625	. PROBABLE LEFT ATRIAL ENLARGEMENT	P >50mS, <-0.10mV V1
PR	130		
QRSD	97		
QT	356		
QTcB	450		
QTcF	416		
--AXIS--			
P	62		
QRS	47		
T	33		

- BORDERLINE ECG -

12 Lead; Standard Placement Unconfirmed Diagnosis



Device: Speed: 25 mm/sec Limb: 10 mm/mV Chest: 10.0 mm/mV F 60~ 0.15-150 Hz 100B CL P?